TWOP Discussion

AMBLY OPIA AND THE ROLE Q PTOMETRIST











INTRODUCTION #TwopDiscussion

- This is also called "Lazy Eye"
- Occurs when one or both eyes does not develop properly during childhood
- Common problem in newbornsas well as young children of aptametry
- It is very important to diagnose and treat amblyopia as earlier as possible otherwise, child with amblyopia will not develop normal vision











#TwopDiscussion

CAUSES

- Strabismus
- Refractive errors
- Cataract
- Droopy eyelid/ptosis
- Blockage or deprivation

TYPES



- Refractive amblyopia
- Anisometropic amblyopia
- Meridional amblyopia
- Strabismic amblyopia
- Visual deprivation amblyopia
- Toxic amblyopia











#TwopDiscussion SIGNS AND SYMPTOMS

Signs:

- obvious severe abnormality present
- Rubbing or squinting of eyes
- Misaligned eyes
- Reduced VA
- Droopy eyelided at aptame

Symptoms:

- No symptoms
- Blurred vision
- Reduced contrast sensitivity



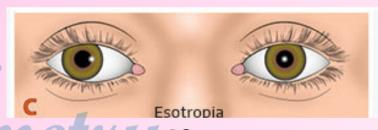







#TwopDiscussi CLINICAL EXAMINATION AND DIAGNOSIS

- Visual Acuity Examination (clinical)
- Refraction (cyclopegic refraction preferred in children)
- Fixation preferences in preverbal children
- Ocular-motor examination
- Assessment of deviation
- lamp examination to rules out any ocular pathology



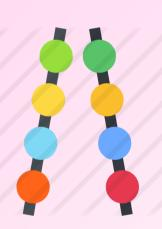









#TwopDiscuss

RISK FACTORS

- Low birth weight
- Prematurity
- Retinopathy of prematurity (retrolental fibroplasia)
- Cerebral palsy
- Mental retardation
- Family h/o anisometropia, strabismus, cataract, and
- amblyopia

MANAGEMENT

- Full optical correction
- Occlusion therapy/patching good eye
- Optical penalization with the atropine eye drops
- Filters to blur better eye
- Optical defocus using glasses/contact lenses
- Dichoptic video games









of Optometry







#TwopDiscussion

SURGICAL INTERVENTION

If amblyopia is due to:

- Cataract: Cataract surgery
- Corneal opacification: Corneal graft
- Blepharoptosis: Tarsal tuck
- Nonclearing vitreous opacities: Vitrectomy.

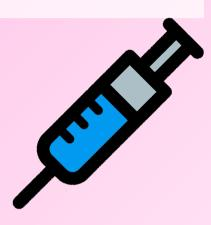

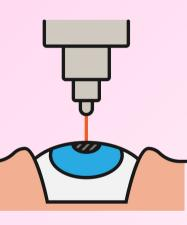







#TwopDiscussio

ROLE OF AN OPTOMETRIST

- Identify patients risk of developing amblyopia
- Accurately diagnose amblyopia
- Minimize the adverse effect of amblyopia
- patients and other health care practitioners regarding visual complications of amblyopia and availability of treatment.









#TwopDiscussion



Wow, what cool content



Leave your comment

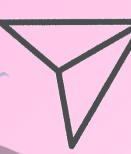

friends



Share with Save, to consult in the future





of Optometry



