

# TWOP TIPS

brought to you by The World of Optometry

# EXAMING OPEN KERATOCONUS PATIENTS



@theworldofoptometry

TheWorldofOptometry



## **DBAG TO THE SIDE #TwopTips**

### TIPS

#### Make note of:

- The potential genetic link of Keratoconus as shown in research. Therefore, ensure to ask the patient about family members such as siblings that may have similar visual symptoms and possible frequent prescription changes.
- The "scissors reflex" that is very difficult to neutralize on objective refraction and thus, using a bracketing technique to find your best possible correction may be necessary

@theworldofoptometry



# **DRAG TO THE SIDE #TwopTips**

### TIPS

# Signs that can be shown up during the progression of Keratoconus:

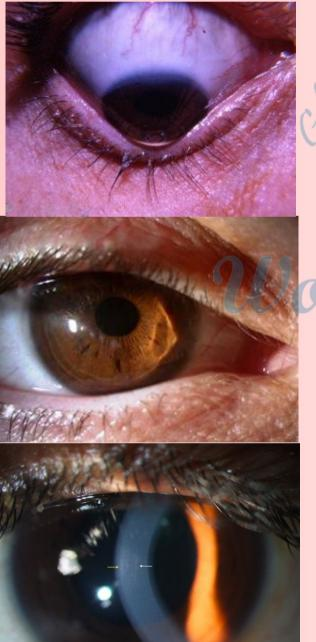

Munson's Sign- V-shaped indentation
of the lower lid due to the steepened
cornea on down gaze.

- Rizutti's Sign- Conical reflection seen on the iris when a penlight is shone at an oblique angle to the cornea.
- Vogt's Striae- Fine folds seen in the posterior stroma.
- Fleischer's Ring- Iron deposit ring in the Descemet's membrane.
- Hydrops- Stromal edema due to break in the Descemet's membrane

@theworldofoptometry



# DBAG TO THE SIDE **#TwopTips**

### TIPS

 $(\Lambda)$ 

# Always carry out the following assessments during patients visits:

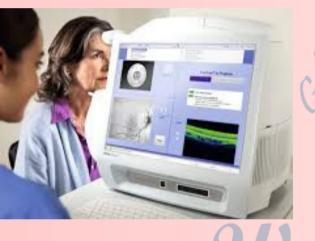

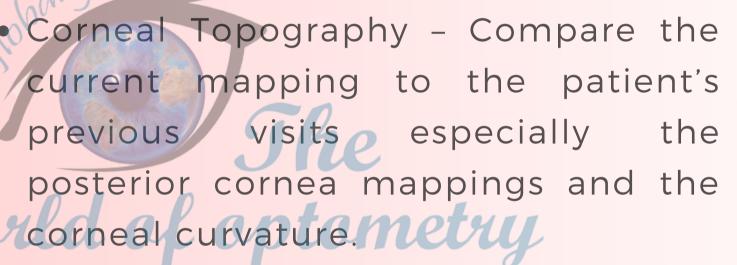



- Central Corneal Thickness Be sure to catch this measurement at the cone.
- And of course, continue to look out for the signs such as Hydrops on subsequent visits.

@theworldofoptometry

TheWorldofOptometry



### **DBAG TO THE SIDE #TwopTips**

### TIPS

#### And of course, patient education!!



 There are many treatments for Keratoconus depending on the severity of the condition. Be sure to inform the patient based on their current severity. It wouldn't be effective to give in depth explanation of corneal grafts to a mild keratoconus patient likewise giving in depth explanation of soft contact lenses to a severe keratoconus patient.

• Share websites or pamphlets with the patient where they can learn more about their condition.

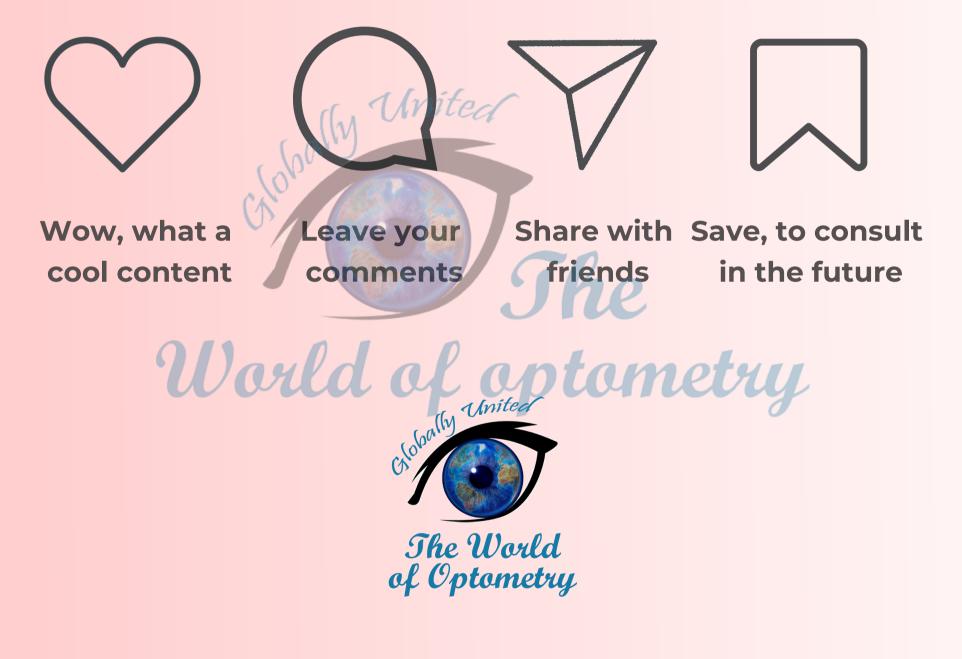

#### **#TwopTips**

@theworldofoptometry

TheWorldofOptometry

f